Thrombocytopenia in a Filipino Child with Mosaic Monosomy 21/ Ring Chromosome 21

Barbra Charina V. Cavan¹, Edgardo Martin C. Serafica², Margaret S. Modequillo^{1,2}, Cynthia F. Melicor^{1,2}

¹Department of Pediatrics, Cebu Doctors' University Hospital, Cebu City; ²Department of Pediatrics, Chong Hua Hospital, Cebu City

ABSTRACT

We present a two year old female with mosaic monosomy 21 and ring chromosome 21 on chromosomal analysis. Pertinent features include delayed developmental milestones, intrauterine growth retardation (IUGR), seizures, microcephaly, down slanting palpebral fissures, broad nasal tip, cleft lip, overfolded ears and persistent thrombocytopenia since birth.

Key Words: monosomy 21, ring chromosome 21

Introduction

Monosomy21 and ring chromosome21 are two cytogenetic abnormalities well described in literature. Monosomy 21, which may involve a deletion of the whole chromosome or just a portion of the q arm, has been described as having variable phenotypic features including IUGR, psychomotor retardation, hypertonia, anti-mongoloid slant, prominent nasal bridge, low set ears, micrognathia, arthrogryposislike symptoms, heart defects and mental retardation.¹⁴ Other reports on partial deletions have described patients with thrombocytopenia, immunologic problems such as leukocyte adhesion deficiency, and holoprosencephaly.^{3,5,6,7,8} A mouse model with 21q- reported by Besson showed modulation of inflammatory and airway responses.⁹

Likewise, ring chromosome 21 presents with variable features because telomeric deletions can occur, but larger rings can have duplications that involve the Down Syndrome Critical Region (DSCR).¹⁰ Semilobar holoprosencephaly with dysmorphic features, epilepsy with mental retardation, cleft palate and hypogammaglobulinemia are just some of the case reports on ring chromosome 21 presenting with monosomy 21 features due to deletions.^{11,12}

We present here a Filipino child with mosaic monosomy 21 and ring chromosome 21.

Case Report

Our patient was a 1 year 5 month old female, the only child of a non-consanguineous Filipino couple. She was born to a 24 year old primigravid, with pregnancy complicated by prenatal ultrasound findings of intrauterine growth retardation at 5 months age of gestation (AOG) and oligohydramnios at 8 months AOG. She was delivered at 36-37 weeks by caesarian section due to fetal distress. Birth weight was 1.2 kg and pediatric aging was at 36-37 weeks. A unilateral cleft lip was noted at birth which led to feeding problems. Baseline CBC showed thrombocytopenia but the patient had no signs of bleeding. She was given platelet transfusions. After discharge from the nursery, regular monitoring of her persistent thrombocytopenia was done but since there was no bleeding, no further transfusions were given. The patient later developed frequent eye discharges due to lacrimal duct obstruction. Developmental milestones were delayed. At 1 year of life, she developed seizures. Her EEG was abnormal and the magnetic resonance spectroscopy (MRS) showed a possible focal cortical dysplasia on the left frontal lobe. She was started on oxycarbazepine which provided good control of the seizures.

Review of the family history revealed that one maternal grandmother has cleft lip and palate but did not have any of the other features in our patient. She had normal intelligence.

On physical examination at 1 ^{1/2} years of age, the patient's weight, height and head circumference were all below the 5th percentile for age. Aside from the surgically corrected unilateral (right) cleft lip, she had downslanted palpebral fissures with eye discharges, median epicanthic folds, ptosis of the left eye, deeply set right eye, wide nasal bridge, a broad nasal tip, small ears that were low set with prominent antihelices and overfolded helices, malocclusion of the teeth, proximal thumb insertion, low arched feet, hypoplastic toe nails and dorsiflexed big toes (Figure 1). No murmur was appreciated.

Corresponding author: Barbra Charina V. Cavan, MD Department of Pediatrics, Cebu Doctors' University Hospital, Osmena Blvd., Cebu City, Philippines Telephone: (+63)(32)414-1108 E-mail: cavanbarbie@yahoo.com

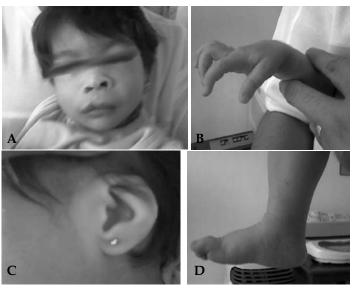

Figure 1. A) Broad nasal tip and the surgically corrected cleft lip; B) Proximal thumb insertion; C) Small lowset ear with overfolded helix and prominent antihelix; D) Slightly dorsiflexed toe.

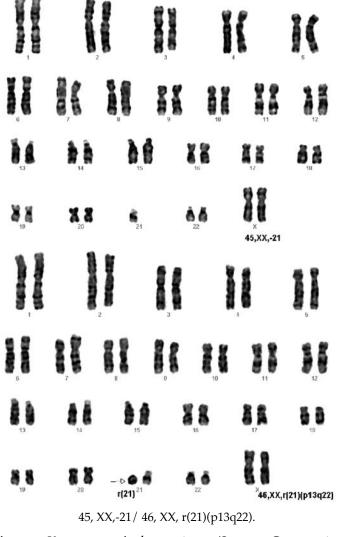

Figure 2. Karyotype of the patient. (Source: Cytogenetics Laboratory, Institute of Human Genetics)

Platelet count has remained low (51,000/uL). Her chromosomal analysis showed: 45, XX,-21/ 46, XX, r(21)(p13q22) (Figure 2). Out of 15 cells, 40% were monosomic for chromosome 21 while the rest had the ring chromosome 21. Imaging studies of the spine revealed a spina bifida occulta.

She has been referred for early intervention services (developmental assessment, physical and occupational therapy) and parents have been advised regarding anticipatory care for all her medical problems.

Discussion

The phenotypic features of our patient are consistent with monosomy 21, including intrauterine and postnatal growth retardation, microcephaly, delayed milestones, deep set eyes, low set ears with overfolded helices, and broad nasal tip. Many of our patient's features are typical of full monosomy 21, as described by Chettouh.² Lacrimal duct system anomalies, cortical dysplasia, cleft lip, spina bifida, and dorsiflexed toe are less commonly reported, as is thrombocytopenia.⁶ Studies have looked at candidate genes on chromosome 21 that may explain the phenotypic and physiologic features. They have included the genes for SIM2, minibrain (MNB), and CD18 gene.⁵ Theories have been put forth that there may be holoprosencephaly genes, and genes for megakaryocytic differentiation in chromosome 21 too.⁶ In our patient, there has been no formal assessment yet for immunodeficiency, a problem which has been described in some patients.^{3,5,6}

Autosomal ring chromosomes usually arise sporadically but approximately 1% of these are inherited.¹³ The patient's parents then are possible asymptomatic carriers of the chromosome 21-structural abnormality. Parental karyotypes were recommended to the family during counseling. Sasagawa's case is a mosaic karyotype, like our patient, with monosomy 21 and ring chromosome 21.¹² However, 87% of the cells had the ring chromosome, while our patient had 60% ring chromosome 21. Features of monosomy 21 and ring 21 do overlap since both involve similar regions of the chromosome. Chettouh et al. attempted to map the features associated with partial monosomy 21.² One of the regions she identified was on 21q22.2 (between markers DS21S11 and DS21S55) and the features associated with a deletion of that region overlap with our patient's findings (intrauterine growth retardation, post natal growth retardation, microcephaly, low set ears, and cleft palate). However, no further detailed study of our patient's breakpoints using other methods like fluorescence-in-situ hybridization was done. Management plans for this patient include control of seizures, physical and occupational therapy, and close monitoring of her platelet count. There is no specific prognosis reported for monosomy 21/ring 21. However, ring syndromes which result to larger genetic imbalance have been known to result to more severe growth retardation and impaired pathways of organ development.¹³ This may hold true for our patient

since she was also monosomic for chromosome 21 in some cells.

Conclusion

We presented a Filipino child with a mosaic karyotype (monosomy 21/ ring chromosome 21) who had the typical features of monosomy 21/ring 21. Parental karyotypes would help determine if the parents are carriers of the ring chromosome. Management of the associated medical issues remains to be a multidisciplinary team approach.

References

- 1. Warren RJ, Rimoin DL, Summitt RL. Identification by Fluorescent Microscopy of the abnormal chromosomes associated with the Gdeletion syndromes. Am J Hum Genet 1973;25:77-81.
- 2. Chettouh Z, Croquette MF, Delobel B, et al. Molecular mapping of 21 features associated with partial monosomy 21: involvement of the APP-SOD1 region. Am J Hum Genet. 1995;57:62-71.
- 3. Ohga S, NakaoF, Narazaki O, et al. Hypogammaglobulinemia in a patient with ring chromosome 21. Arch Dis Child. 1997;77:252-254.
- Matsumoto M, Ohashi H, Tsukahara M, Kim KC, Soeda E, Niikawa N. Possible narrowed assignment of the loci of monosomy 21-associated microcephaly and intrauterine growth retardation to a 1.2-Mb Segment at 21q22.2 (Letter to the editor). Am J Hum Genet. 1997;60:997-999.
- Rivera-Matos IR, Rakita RM, Mariscalco MM, Elder FFB, Dreyer SA, Cleary TG. Leukocyte adhesion deficiency mimicking Hirschsprung disease. J Pediatr. 1995;127(5):755-757.
- 6. Huret JL, Leonard C. Chromosome 21 and platelets: a gene dosage effect? [Letter to the Editor]. Clin Genet. 1997; 51(2): 140-141.
- Valero R, Marfany G, Gil-Benso R, et al. Molecular characterisation of partial chromosome 21 aneuploidies by fluorescent PCR. J Med Genet. 1999;36:694-699.
- De Vries BBA, Winter R, Schinzel A, van Ravenswaaij-Arts C. Telomeres: a diagnosis at the end of the chromosomes. J Med Genet. 2003;40:385-398.
- 9. Besson V. Modeling the monosomy for the telomeric part of human chromosome 21 reveals haploinsufficient genes modulating the inflammatory and airway responses. Hum Mol Gen. 2007;16(17):2040-52.
- 10. Crombez EA, Dipple KM, Schimmenti LA, and Rao N. Duplication of the Down Syndrome critical region does not predict facial phenotype in a baby with a ring chromosome 21. Clin Dysmorphol. 2005; 14:183-187.
- Dalgleish R, Duckett DP, Woodhouse M, Shannon RS, Young ID. Apparent monosomy 21 owing to a ring 21 chromosome: parental origin revealed by DNA analysis. J Med Genet. 1988;25(12):851-4.
- 12. Sasagawa M, Kasahara K, Nakajima E, Kameyama S. A case of ictal confusion with ring chromosome 21: symptoms and results of examination compares with those in cases having ring chromosome 20 with nonconvulsive status epilepticus. Epilepsia. 2001; 42 (supplement 6):72.
- Kaiser-Rogers Km, Rao K. Structural Chromosomal Rearrangements. In: Gersen SI and Keagle MB, eds. The Principles of Cytogenetics, 2nd ed.New Jersey: Human Press, 2005.pp.165-206.